TOPCON OCT Angiography Report

ID: M202617823

Name: AGUILAR KANTUN MYRNA ELIZABEH DEL S

Ethnicity: Hispanic
Gender: Female
DOB: Age:

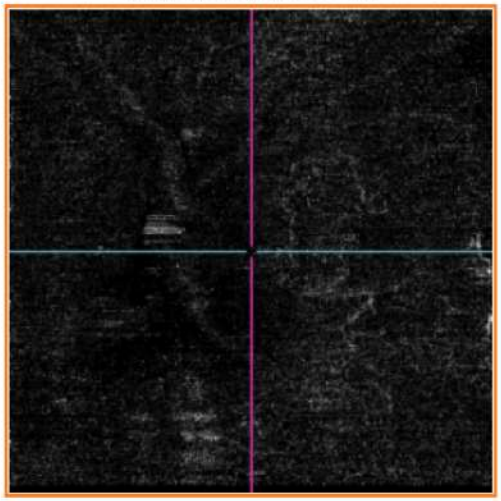
Technician:
Fixation: Disc
Scan: 3D(3.0x3.0mm - 320x320)

Triton

OS(L)

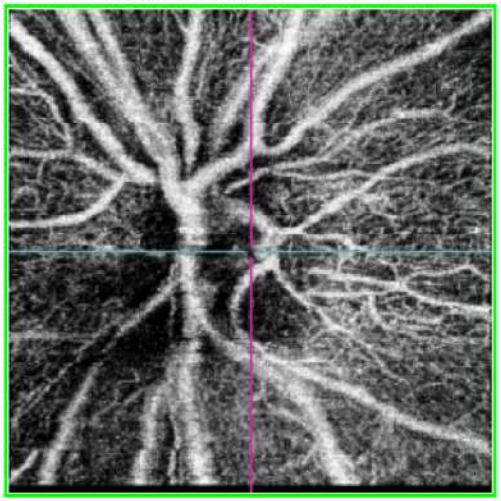
Image Quality: 54 Analysis mode:Fine (2.0.7)
Capture Date:19/02/2026

Angiography (Vitreous)



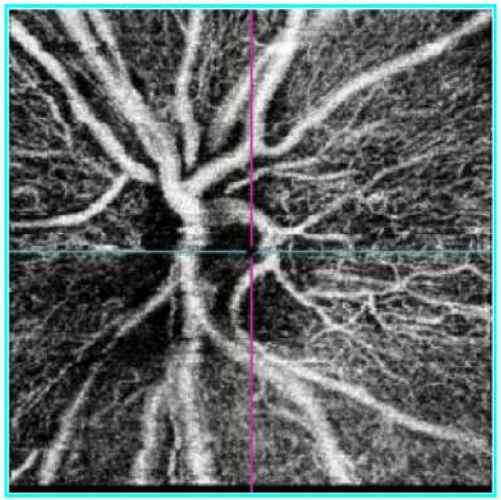
TOP + 0.0 µm ~ ILM + 0.0 µm

Angiography (Optic Disc)



ILM + 0.0 µm ~ BM - 49.4 µm

Angiography (RPC)



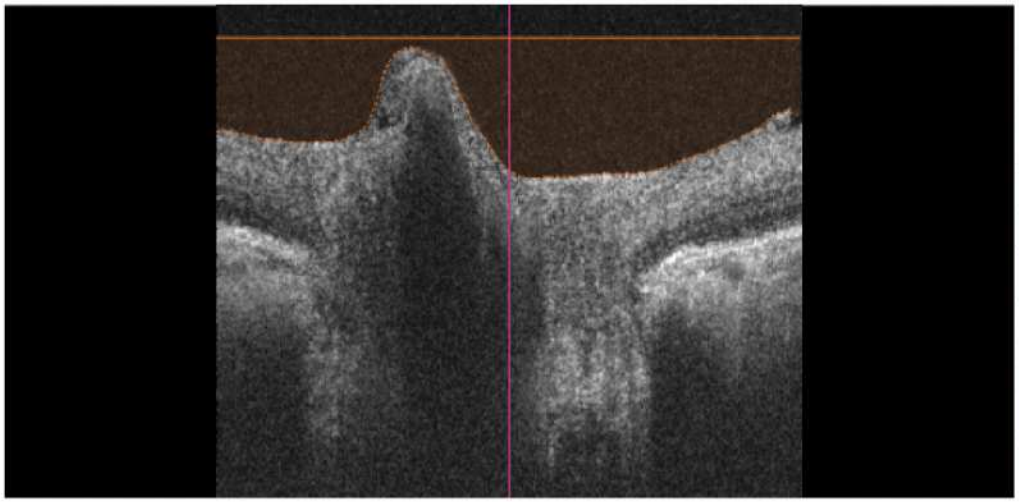
ILM + 0.0 µm ~ RNFL/GCL + 0.0 µm

Angiography (Choriocapillaris)


BM + 0.0 µm ~ BM + 20.8 µm

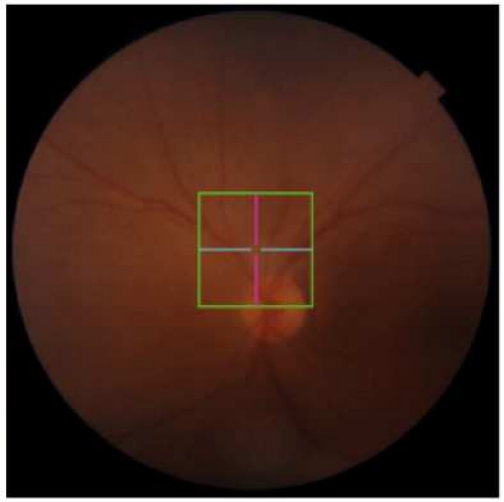
OCT B-Scan



Density Map



Fundus



Comments:

Signature:

Date:

Print Date: 20/02/2026 19:11:33