TOPCON OCT Angiography Report

ID: B202620663
Name: ESQUIVEL BACELIS BERTHA MARIA

Ethnicity: Hispanic
Gender: Female
DOB: 30/04/1954 Age: 72

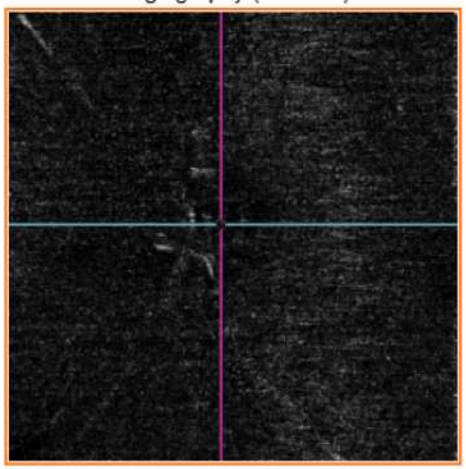
Technician:
Fixation: Disc
Scan: 3D(6.0x6.0mm - 320x320)

Triton

OS(L)

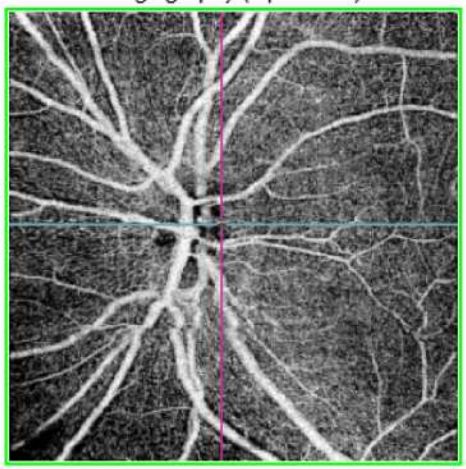
Image Quality: 64 Analysis mode:Fine (2.0.7)
Capture Date:20/08/2026

Angiography (Vitreous)



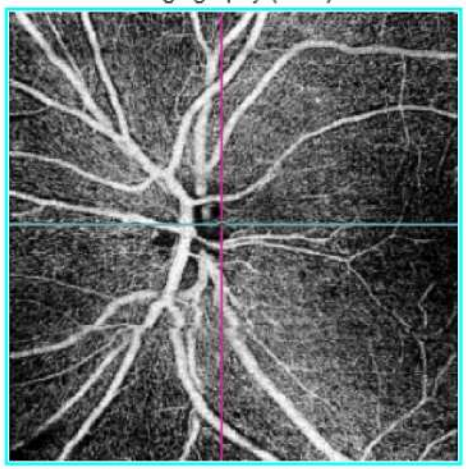
TOP + 0.0 µm ~ ILM + 0.0 µm

Angiography (Optic Disc)



ILM + 0.0 µm ~ BM - 49.4 µm

Angiography (RPC)



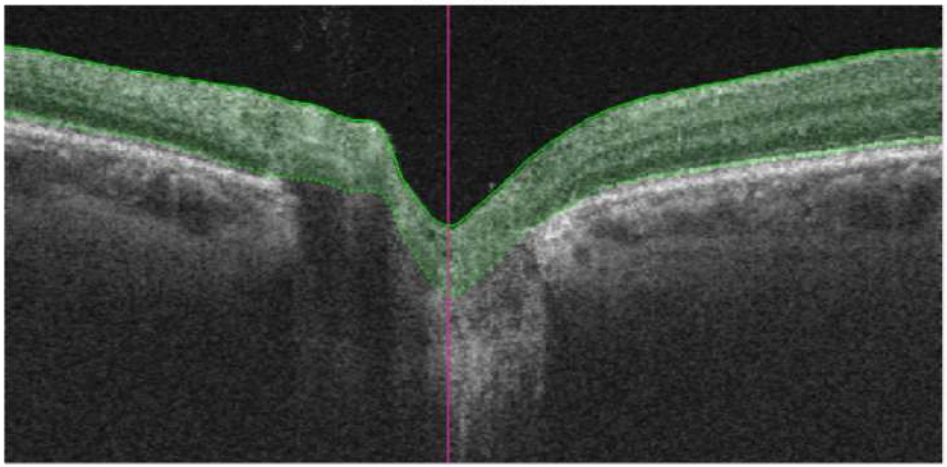
ILM + 0.0 µm ~ RNFL/GCL + 0.0 µm

Angiography (Choriocapillaris)

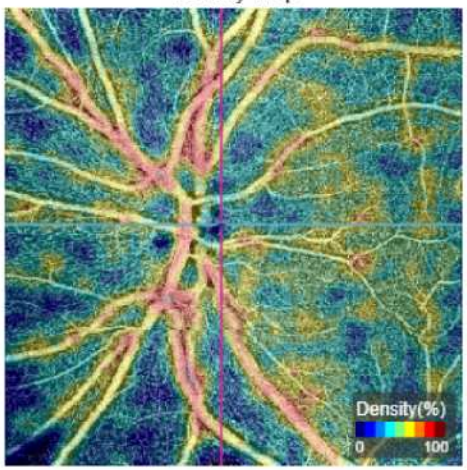


BM + 0.0 µm ~ BM + 20.8 µm

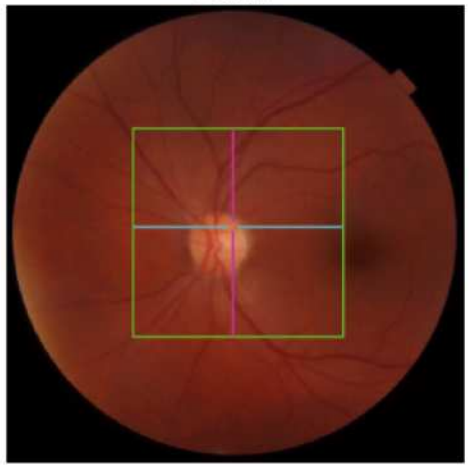
OCT B-Scan



Density Map



Fundus



Comments:

Signature:

Date:

Print Date: 24/08/2026 20:18:16